RESEARCH ARTICLE

Open Acc<u>ess</u>



Evaluation of anti-inflammatory and gastric anti-ulcer activity of *Phyllanthus niruri* L. (Euphorbiaceae) leaves in experimental rats

Ronia Mostofa¹, Shanta Ahmed¹, Mst. Marium Begum², Md. Sohanur Rahman³, Taslima Begum¹, Siraj Uddin Ahmed¹, Riazul Haque Tuhin¹, Munny Das⁴, Amir Hossain¹, Manju Sharma⁵ and Rayhana Begum^{1*}

Abstract

Background: The medicinal plants signify a massive basin of potential phytoconstituents that could be valuable as a substitute to allopathic drugs or considered as an analogue in drug development. *Phyllanthus niruri* L. (Euphorbiaceae) is generally used in traditional medicine to treat ulcer and inflammation. In this project we investigated the methanolic extract of leaves of *Phyllanthus niruri* for anti-inflammatory and anti-ulcer activity.

Methods: The anti-inflammatory activity of methanol extract of *Phyllanthus niruri* leaves was evaluated at the doses of 100, 200 and 400 mg/kg, p.o. while using ibuprofen (20 mg/kg, p.o) as the standard drug. The animals used were Swiss albino rats. Inflammation was induced by injecting 0.1 ml carrageenan (1% w/v) into the left hind paw. Paw tissues from the different groups were examined for inflammatory cell infiltration. On the other hand, antiulcer activity of methanolic extract of *P. niruri* leaves at the doses of 100, 200 and 400 mg/kg, p.o. were examined against ethanol-acid induced gastric mucosal injury in the Swiss albino rats - keeping omeprazole (20 mg/kg, p.o.) as reference. The rats were dissected and the stomachs were macroscopically examined to identify hemorrhagic lesions in the glandular mucosa.

Results: *P. niruri* significantly (p < 0.01) decreased carrageenan-induced paw edema; it exhibited a reduction of 46.80%, 55.32% and 69.14% at doses of 100, 200 and 400 mg/kg, respectively. These findings were further supported by the histological study. The methanolic extract also disclosed good protective effect against ethanol-acid induced gastric mucosal injury in the rats. Administration of the extract's doses (100, 200 and 400 mg/kg) demonstrated a significant (p < 0.01) reduction in the ethanol- acid induced gastric erosion in all the experimental groups when compared to the control. The methanolic extract at the higher dose (400 mg/kg) resulted in better inhibition of ethanol-acid induced gastric ulcer as compare to omeprazole (20 mg/kg). Histological studies of the gastric wall revealed that toxic control rats revealed mucosal degeneration, ulceration and migration of numerous inflammatory cells throughout the section. On the other hand, MEPN treatment groups showed significant regeneration of mucosal layer and significantly prevented the formation of hemorrhage and edema.

Conclusions: The investigation suggests that methanolic extract of *P. niruri* leaf possess anti-inflammatory activity and promotes ulcer protection as ascertained by regeneration of mucosal layer and substantial prevention of the formation of hemorrhage and edema.

Keywords: Phyllanthus niruri, Phytochemical, Anti-inflammatory, Anti-Ulcer

* Correspondence: rayhana_kushum78@yahoo.com

¹Department of Pharmacy, Primeasia University, Dhaka 1213, Bangladesh Full list of author information is available at the end of the article



[©] The Author(s). 2017 **Open Access** This article is distributed under the terms of the Creative Commons Attribution 4.0 International License (http://creativecommons.org/licenses/by/4.0/), which permits unrestricted use, distribution, and reproduction in any medium, provided you give appropriate credit to the original author(s) and the source, provide a link to the Creative Commons license, and indicate if changes were made. The Creative Commons Public Domain Dedication waiver (http://creativecommons.org/publicdomain/zero/1.0/) applies to the data made available in this article, unless otherwise stated.

Background

Currently, various steroidal and non-steroidal antiinflammatory drugs (NSAID) are being used to treat inflammatory diseases. Gastrointestinal bleeding and ulceration are the most recurrent and formidable problems linked with NSAID [1]. Because of these side effects, researchers are in dire need to develop safer compounds. The gastric mucosal lesions caused by ethanol, were reported as by prying with the gastric defensive mechanisms [2]. While there are many products used against gastric ulcers, most of these drugs generate several adverse reactions [3]. To study the effects of drugs on the acute phase of inflammation, models were designed to induce inflammation in rat paws by injecting pro-inflammatory agents such as carrageenan, dextran, formaldehyde etc. [4]. Carrageenan-induced paw edema animal model is usually used to assess the contribution of natural products in weathering the biochemical changes associated with acute inflammation. While the carrageenan model is typically associated with activation of the cyclooxygenase pathway and is delicate to glucocorticoids and prostaglandin synthesis antagonists, the early phase of the carrageenan reaction is due to the release of serotonin and histamine [5].

Due to the mounting concentration in the alternative therapies in current years, herbal products have become popular [6, 7]. P. niruri L. (Euphorbiaceae), leaves extract is one such herbal drug currently undertaken in this study primarily to explore its anti-inflammatory and anti-ulcerogenic potential in animal model. P. niruri can be found in the tropical regions of Asia and America. The common names of the plant are stonebreaker or seed-under-leaf. P. niruri is a chief plant in the Ayurvedic tradition to treat stomach, genitourinary system, liver, kidney and spleen conditions. The medicinal use of the plant in disorders includes dysentery, influenza, vaginitis, tumors, diabetes, jaundice, dyspepsia etc. The various extracts of the plant also proved to act as antiviral and antibacterial agent [8-10]. Indigenous women have also used the plant for menstruation and uterus problems [11]. Many active phytochemicals such as flavonoids, alkaloids, terpenoids, lignin, polyphenols, tannins, coumarins and saponins have been recognized from various parts of P. niruri. Extracts of this herb have been proven to have therapeutic effects in many preclinical studies. Phyllanthus niruri has been reported to be an effective antiinflammatory [12], analgesic [13], gastroprotective [14], anti-diabetic [15], hepatoproctive [16-18], anti-malarial [19, 14] and antispasmodic [20]. In Bangladesh, P. niruri grows all over the country. According to a previous study, the aerial part of this plant has been reported for its antiinflammatory activity [12]. Besides, it has been stated that the leaves of P. niruri contain profound amount of flavonoids and polyphenolics [21] which possess significant activity against inflammation and ulcer [22, 23]. However, there were no reports on the anti-inflammatory and antiulcer effect of *P. niruri* regarding Bangladeshi species, which encouraged us to evaluate the anti-inflammatory and antiulcer activity of *P. niruri* in rats. Because of the potentials of *P. niruri* as a medicinal plant in Bangladesh, interest in this plant is justifiable to seek antiinflammatory and antiulcer activities. In addition the effect of *P. niruri* leave extract on inflammation and gastric ulcer was also assessed histologically.

Methods

Plant material

The fresh leaves of *Phyllanthus niruri* L. (Euphorbiaceae) were collected in the months of January-February 2015 from Banani, Dhaka, Bangladesh. The plant was authenticated from the Bangladesh National Herbarium, where a voucher specimen was deposited (voucher no.- 41,684).

Drugs and chemicals

Ibuprofen and omeprazole were obtained from the pharmaceutical industry ESKAYEF BANGLADESH LIMITED. Carrageenan was obtained from Sigma Aldrich Chemicals, Germany. All other chemicals were obtained from Merck (Darmstadt, Germany) and were of analytical grade.

Extraction procedure

Fresh leaves of *P. niruri* were cleaned and dried in an oven at 45 °C. Dried sample was pulverized to a coarse powder using a grinder. About 200 g of coarse powders were soaked in 95% methanol in a conical flask (600 ml), plugged with cotton and then covered with aluminum foil for seven days with occasional stirs. After seven days the preparation was filtered and the filtrate was collected for the preparation of extract. The filtrate was reduced by rotary evaporator and kept in normal air for few days to facilitate evaporation of the remaining solvent. The residue was then weighed (26 g) and stored in a sealed container.

Phytochemical analysis

Phytochemistry is the branch of chemistry, deals with the chemical nature of the plant or plant products (chemistry of natural products). Plants contain many chemical constituents which are therapeutically active or inactive like carbohydrates, triterpenoids, alkaloids, glycosides, tannins, flavonoids, essential oils and other similar secondary metabolites. Qualitative phytochemical analyses were done using the standard procedures [24].

Test for carbohydrates

Molisch's test

To 2 ml of extract, 2-3 drops of alpha naphthalene solution in alcohol was added and shaken for 2 min. 1 ml of

concentrated sulphuric acid was added slowly from the sides of the test tube. A deep violet colour at the junction of two layers indicated the presence of carbohydrates.

Test for saponin

Foam test

The methanol extract (50 mg) was diluted with distilled water and made up to 20 ml. The suspension was shaken in a graduated cylinder for 15 min. Appearance of persistent foam indicated the presence of saponins.

Test for alkaloids

Dragendorff's test

The methanol extract (6 g.) of the plant was dissolved in 10 ml of distilled water then 2 M hydrochloric acid was added until acidify, Dragendorff's reagent (2 ml) was added and an orange red precipitate indicated the presence of alkaloids.

Test for glycosides

Borntrager's test

For the detection of glycosides, 50 mg of methanol extract was hydrolysed with concentrated hydrochloric acid for 2 h on water bath, filtered and the hydrolysate (4 ml) of filtered hydrolysate was taken in a test tube; 6 ml of chloroform was added and shaken. Chloroform layer was separated and 10% ammonia solution was added to it pink colour indicated the presence of glycosides.

Test for sterols/terpenes

Hoss's reaction

In this test, the methanol extract (20 mg) was taken in chloroform (2 ml) and concentrated sulphuric acid was poured from side of the test tube. The colour of the ring at the junction of the two layers was noted. A violet green colour indicated the presence of cholesterol, sitosterol. A red colour ring showed the presence of sterol/terpenes.

Test for flavonoids

Shimoda test

To dry methanol extract (30 mg), ethanol (2 ml) was added and dropped small piece of Magnesium ribbon. The drop wise addition of conc. HCl leads to the development of colour ranging from orange to red was confirmatory for flavonoids.

Test for phenolics and tannins Ferric chloride test

The extract (20 mg) was added in 2 ml of 1% ferric chloride solution, a purple or red colour indicated the presence of phenols.

One to 2 ml of methanol extract, a few drops of 5% aqueous ferric chloride solution was added. A bluish black colour was produced which disappears on addition

of few ml of dilute sulphuric acid followed by the formation of a yellowish-brown precipitate indicated the presence of tannins.

Test for anthraquinone Borntrager test

3 ml of extract, 3 ml Benzene and 5 ml 10% ammonia solution were added and thereafter shaken properly. Appearance of a pink, red or violet colour in the ammoniacal (lower) phase was taken as the presence of free anthraquinones.

Test for coumarin glycosides NaOH test

A small amount of methanol extract was placed in test tube and covered the test tube with a filter paper moistened with dilute sodium hydroxide solution. The covered test tube was placed on water bath for several minutes. Removed the paper and exposed it to ultraviolet (UV) light, the paper showed green fluorescence.

Anti-inflammatory activity

Experimental animal

Female Swiss albino rats weighing 120-150 g were used in the experiment. Animals were housed in polypropylene cages in groups of six per cage and were kept in a room maintained at 25 ± 2 °C with a 12 h light-dark cycle, and were allowed to acclimatize for one week before the experiment commenced. They were given free access to standard laboratory animal feed and water ad libitum. They were fasted over night before the experimental procedures began and all surgeries were performed under isoflurane (5% in 100% oxygen) anesthesia. The procedures were conducted with efforts to minimize preventable harm to the rats. Animal care and research protocols were centered on values and guidelines sanctioned by the Guide for the Care and Use of Laboratory Animals (NIH publication No: 85-23, revised in 1985). The prior approval for conducting the experiments on rats was obtained from the Departmental Ethics Committee of Dhaka University.

Induction of inflammation in experimental animals

The methanolic extract of *P. niruri* (MEPN) was evaluated for anti-inflammatory activity as recommended by Winter et al. [25], injecting the edematogenic agent, explicitly carrageenan on adult albino rat [26].

There were six groups containing six rats each. Ibuprofen (20 mg/kg) was used as the reference standard. The extract was administered orally in the form of a suspension with 2 to 3 drops of tween 80 at doses of 100, 200 and 400 mg/kg respectively in the treatment group. The normal healthy group received distilled water only. All the test samples were administered orally (0.5 ml) 30 min prior to injection of carrageenan (0.1 ml of 1% w/v solution in distilled water) in the sub planted region of right paw of each rat. However, the control group received no carrageenan injection. The swelling of the paws were measured by slide calipers in one hour intervals. The observations were tabulated. The percentage of inhibition of paw edema was calculated at the end of the 6th hour.

The experimental animals were divided into the following groups and received the subsequent treatments accordingly:

Groups	Treatment
Group I	0.5 ml/day distilled water, p.o.; (Normal control, NC)
Group II	0.5 ml/day distilled water, p.o. + 0.1 ml of carrageenan; (Carrageenan control, CC)
Group III	20 mg/kg/day ibuprofen, p.o. + 0.1 ml of carrageenan; (IP-20)
Group IV	100 mg/kg/day methanolic extract of <i>P. niruri,</i> p.o. + 0.1 ml of carrageenan; (MEPN-100)
Group V	200 mg/kg/day methanolic extract of <i>P. niruri</i> , p.o. + 0.1 ml of carrageenan; (MEPN-200)
Group VI	400 mg/kg/day methanolic extract of <i>P. niruri,</i> p.o. + 0.1 ml of carrageenan; (MEPN-400)

The increase in paw thickness and percentage of inhibition in control/treatment were calculated using the following formula:

Increase in paw thickness in control or treatment

group = PC or PT = Pt - Po

Percentage of inhibition in paw thickness in the

treatment group = $PC - PT \times 100/PC$

Where, Pt = paw thickness at time t, Po = initial paw thickness, PC = Increase in thickness of paw of the control group and PT = Increase in thickness of paw of the treatment group [27].

Induction of ulcer

The animals were barred from access to any nutrients for a day and were only allowed access to drinking water for two hours before the experiment commenced. During the fasting period, the rats were placed individually in separate cages to prevent coprophagy. Thirty minutes after pre-treatment with standard (omeprazole at the dose of 20 mg/kg, p.o.) and test samples (MEPN at the doses of 100, 200 and 400 mg/kg p.o.), gastric ulcers were induced with ethanol-acid in these groups of rats (25 ml per kg of 0.3 M HCl in 60% ethanol) [28]. These rats were sacrificed 90 min after induction and their stomachs were immediately excised. Each stomach was opened along the larger curvature, washed with distilled water. The gastric mucosa was examined for ulcers by magnifying lens and scoring of ulcer was made as follows [29].

Scoring of Ulcer					
Normal stomach	Red coloration	Spot ulcer	Hemorrhagic streak	Ulcers	Perforation
0	0.5	1	1.5	2	3

Mean ulcer score for each animal was expressed as ulcer index. The percentage of ulcer protection was determined as follows:-

$$\% protection = \frac{control mean ulcer index-test mean ulcer index}{control mean ulcer index} \times 100$$

The experimental animals were divided into six groups, each consisting of six rats and received following treatment:

Groups	Treatment
Group 1	5 ml/kg/day distilled water, p.o.; (Normal control)
Group 2	5 ml/kg/day distilled water, p.o. + 25 ml per kg of 0.3 M HCl in 60% ethanol; (Ethanol control)
Group 3	20 mg/kg/day omeprazole, p.o. + 25 ml per kg of 0.3 M HCl in 60% ethanol;
Group 4	100 mg/kg/day methanolic extract of <i>P. niruri,</i> p.o. + 25 ml per kg of 0.3 M HCl in 60% ethanol;
Group 5	200 mg/kg/day methanolic extract of <i>P. niruri</i> , p.o. + 25 ml per kg of 0.3 M HCl in 60% ethanol;
Group 6	400 mg/kg/day methanolic extract of <i>P. niruri,</i> p.o. + 25 ml per kg of 0.3 M HCl in 60% ethanol;

Histological investigation

At the end of the studies animals were sacrificed while they were under isoflurane (5% in 100% oxygen) anaesthesia. For histological examination, paw tissues were taken 6 h after edema was induced by carrageenan. The tissue slices were immediately fixed in freshly prepared 10% neutral buffered formalin for a minimum of 24 h. On the other hand, specimens of the gastric walls from each rat were kept in 10% buffered formalin for 24 h for histopathological examination following the assessment of ulcer score for anti-ulcer activity. Then the tissue specimens were processed for paraffin embedding tissue sections. The samples were sectioned with a microtome, stained with hematoxyline and Eosin (H and E) and mounted on Canada balsam. All sections were examined under light microscope. Photographs of the lesions were taken with an Olympus photo microscope for observation and documentation of histopathological changes such as oedema, inflammation, infiltration and erosion.

Statistical analysis

The values are represented as mean \pm S.E.M, and statistical significance between treated and control groups was analyzed using One way ANOVA, followed by Dunnett's test where P < 0.05 was considered statistically significant.

Results

Preliminary phytochemical analysis

The traditional use of the species was scientifically validated through the identification of the phytochemicals responsible for their use in indigenous systems of health care. The result of qualitative chemical analysis of the methanolic extract of *P. niruri* is tabulated in Table 1.

Carrageenan induced acute inflammation

Ibuprofen was used as the reference drug during the anti-inflammatory evaluation of the methanolic extract of the leaves of *P. niruri* in carrageenan induced acute inflammation model. Animals that were treated with ibuprofen (20 mg/kg, p.o.) and methanolic extract (100, 200 and 400 mg/kg p.o.) exhibited significant reduction in paw thickness from 1st to the 6th hour (Table 2). After 6 h of carrageenan treatment, swelling and redness were observed in carrageenan control group, while swelling and redness were significantly reduced in the

Phytoconstituents	Methanolic extract of P. niruri
Carbohydrates	+
Saponins	+
Alkaloids	+
Glycosides	-
Terpenoids	+
Steroids	+
Flavonoids	+
Phenolics and Tannins	+
Anthraquinone	-
Coumarins glycosides	+

+ = Present, - = Absent

groups which were given MEPN. Fig. 1 showed the images of the inflamed paw of the groups viz., carrageenan control, standard and treatment groups at 6 h after carrageenan injection. The results obtained at the end of the study disclosed that the extract exhibited significant (p < 0.01) anti-inflammatory activity in inflamed rat paws, when compared with carrageenan control. At the end of the study, ibuprofen (20 mg/kg) treated group showed 64.89% of inhibition. Oral administration of methanolic extract at the doses of 100, 200 and 400 mg/kg reduced paw edema by 46.80, 55.32 and 69.14%, respectively when compared with control group at the 6th hour after carrageenan injection.

Histopathology of paw tissue

Fig. 2a showed a section from the rat paw received only distilled water without carrageenan injection. The tissue architecture was preserved, showing dermal collagen and minimal number of leukocytes. Fig. 2b demonstrated the carrageenan induced section, elicit migration of numerous inflammatory cells throughout the section was observed. On the other hand, ibuprofen (20 mg/kg) treated group revealed appearance of only few inflammatory cells (Fig. 2c). However, groups treated with methanolic extract of *P. niruri* at doses of 100 and 200 mg/kg displayed moderate to minimal number of inflammatory cells infiltration (Fig. 2d, e, respectively). The inflammatory cells' infiltration was almost completely reduced by the treatment with methanolic extract of *P. niruri* at the dose of 400 mg/kg when compared with CC group (Fig. 2f).

Effect of P. niruri on ethanol-induced gastric ulcer

In ethanol control animal, oral administration of ethanol produced characteristic lesions in the glandular portion of rat's stomach which appeared as elongated bands of thick, black & dark red lesions. MEPN showed significant protection index of 69.59, 74.32 and 80.40% with the dose of 100, 200 and 400 mg/kg/day, p.o. respectively in comparison to ethanol control. Whereas omeprazole (standard drug) reduced ulcer by 75.00% (Results are tabulated in Table 3).

Gross evaluations of gastric lesions

Ethanol controlled rats exhibited severe mucosal injury whereas, the rats that were treated with *P. niruri* leaves extract before ethanolic induction had significantly reduced areas of gastric ulceration revealing flattening of gastric mucosal folds compared to rats treated with only distilled water. There were no significant differences between doses of 200 and 400 mg/kg methanolic extract in terms of area of ulceration. It was also observed that protection of gastric mucosa was more prominent in rats treated with 400 mg/kg methanolic extract (Fig. 3).

Groups	NC	CC	IP-20	MEPN-100	MEPN-200	MEPN-400
Dose mg/kg			20 mg/kg ibuprofen	100 mg/kg extract	200 mg/kg extract	400 mg/kg extract
Initial paw thickness (cm)	0.49 ± 0.07	0.42 ± 0.06	$0.45 \pm 0.09^{b^*}$	$0.44 \pm 0.05^{b^*}$	$0.44 \pm 0.08^{b^*}$	$0.43 \pm 0.06^{b^*}$
Paw thickness (cm) after 1 h	0.49 ± 0.05	$0.74 \pm 0.08^{a^*}$	$0.52 \pm 0.07^{b^*}$	$0.6 \pm 0.07^{b,c}$	$0.58 \pm 0.05^{b,c}$	$0.51 \pm 0.07^{b^*}$
Paw thickness (cm) after 2 h	0.49 ± 0.08	$0.83 \pm 0.07^{a^{**}}$	$0.57 \pm 0.05^{b^{**}}$	$0.67 \pm 0.04^{b,c}$	$0.63 \pm 0.05^{b^*}$	$0.57 \pm 0.06 b^{**}$
Paw thickness (cm) after 3 h	0.49 ± 0.05	$0.91 \pm 0.09^{a^{**}}$	$0.62 \pm 0.10^{b^{**}}$	$0.7 \pm 0.06^{\rm b,c}$	$0.66 \pm 0.06^{b^*}$	$0.6 \pm 0.08^{b^{**}}$
Paw thickness (cm) after 4 h	0.49 ± 0.06	$0.99 \pm 0.11^{a^{**}}$	$0.58 \pm 0.10^{b^{**}}$	$0.68 \pm 0.09^{b^*}$	$0.62 \pm 0.07^{b^{**}}$	0.56 ± 0.09 b**
Paw thickness (cm) after 5 h	0.49 ± 0.08	$0.96 \pm 0.09^{a^{**}}$	$0.49 \pm 0.07^{b^{**}}$	$0.65 \pm 0.10^{b^*}$	$0.59 \pm 0.07^{b^{**}}$	0.48 ± 0.06 b**
Paw thickness (cm) after 6 h	0.48 ± 0.06	$0.94 \pm 0.07^{a^{**}}$	$0.33 \pm 0.09^{b^{**}}$	$0.50 \pm 0.06^{b^{**}}$	$0.42 \pm 0.07^{b^{**}}$	$0.29 \pm 0.07 b^{**}$

Table 2 Anti-inflammatory effect of *Phyllanthus niruri* methanolic extract on carrageenan induced changes in paw thickness in experimental rats

Each value is Mean \pm S.E.M (n = 6). (*) indicates statistically significant difference from respective group using one way analysis of variance, followed by Dunnett's multiple comparison test (*p < 0.05 and **p < 0.01). ^cindicates statistically no significant difference from respective group using one way analysis of variance, followed by Dunnett's multiple comparison test (p > 0.05). ^awhen compared with normal control, ^bwhen compared with carrageenan control; NC- Normal control, CC- Carrageenan control, IP-20 – ibuprofen 20 mg/kg/day, MEPN-100 -methanolic extract of *P. niruri* 100 mg/kg/day, MEPN-200- methanolic extract of *P. niruri* 200 mg/kg/day, MEPN-400 - methanolic extract of *P. niruri* 400 mg/kg/day.

Histological evaluation of gastric lesions

Fig. 4a shows a section from the subject that received only distilled water without induction of ulcer. The section of gastric mucosal layer showed normal tissue architecture and absence of gastric tissue degeneration. Whereas the ethanol control group demonstrated mucosal degeneration, ulceration and migration of numerous inflammatory cells throughout the section (Fig. 4b). However, administration of omeprazole (20 mg/kg) showed no significant change in histopathology and in turn revealed

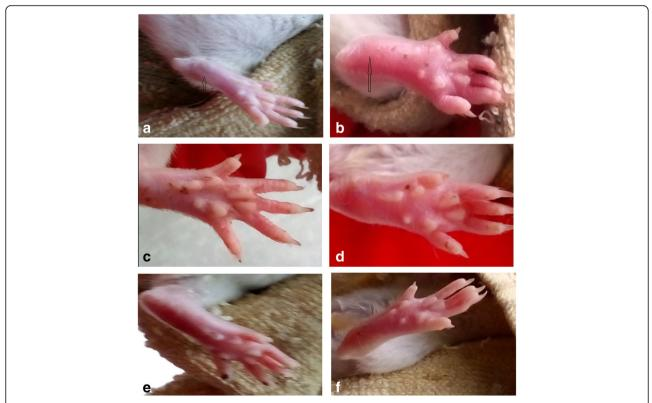

Fig. 1 Effect of methanolic extract of *P. niruri* on carrageenan induced paw edema after 6 h. **a** = Normal control: no erythema and inflammation were observed. **b** Carrageenan control: severe erythema and swelling were observed. **c** 20 mg/kg ibuprofen: mild amount of erythema and swelling were observed. **d** 100 mg/kg methanolic extract of *P. niruri*: moderate amount of erythema and swelling were observed. **d** 400 mg/kg methanolic extract of *P. niruri*: moderate amount of erythema and swelling were observed. **f** 400 mg/kg methanolic extract of *P. niruri*: mild amount of erythema and swelling were observed. **f** 400 mg/kg methanolic extract of *P. niruri*: mild amount of erythema and swelling were observed. **f** 400 mg/kg methanolic extract of *P. niruri*: mild amount of erythema and swelling were observed. The small arrow indicates the absence of swelling and erythema whereas the large arrow indicates severe swelling and erythema in the rats paw

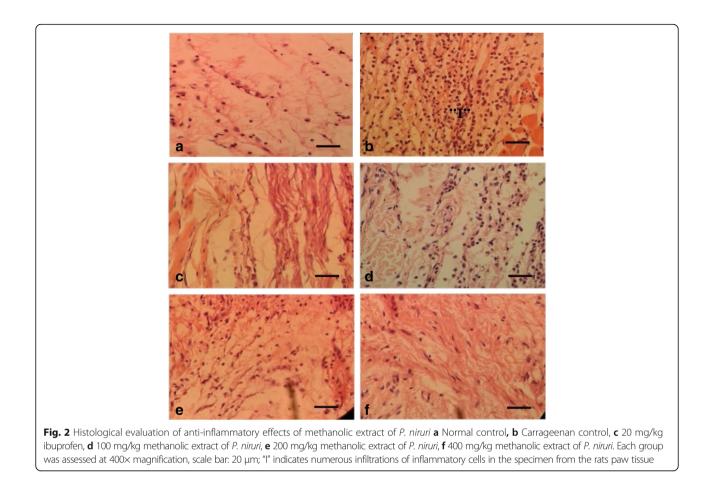

regeneration of structure and prevention of hemorrhage and edema (Fig. 4c). MEPN at the dose of 100 mg/kg exhibited moderate regeneration (Fig. 4d). On the other hand, MEPN at the doses of 200 and 400 mg/kg displayed significant regeneration of mucosal layer and expressively prevented the development of hemorrhage and edema (Fig. 4e, f respectively).

Table 3 Effect of *P. niruri* leaves extract on various parameters

 in ethanol induced gastric ulcer

george and george and a second s				
Groups	Ulcer index	% Protection		
Normal control	1.56 ± 0.04	-		
Ethanol control	$14.8 \pm 1.03^{a^{**}}$	-		
Omeprazole 20 mg/kg	$3.7 \pm 0.06^{b^{**}}$	75.00		
MEPN 100 mg/kg	$4.5 \pm 0.05^{b^{**}}$	69.59		
MEPN 200 mg/kg	$3.8 \pm 0.03^{b^{**}}$	74.32		
MEPN 400 mg/kg	$2.9 \pm 0.05^{b^{**}}$	80.40		

MEPN- methanolic extract of P. niruri

Each value is Mean \pm S.E.M (n = 6). (*) indicates statistically significant alteration from respective group using one way analysis of variance followed by Dunnett's multiple comparison test (*p < 0.01). ^awhen compared with normal control, ^bwhen compared with ethanol control

Discussion

Upon phytochemical screening the methanolic extract of *P. niruri* disclosed the presence of alkaloids, phenols, steroids, triterpinoids, flavonoids and coumarins. Many studies have reported that certain terpenoids, steroids and phenolic compounds (tannins, coumarins and flavonoids) have protective effects due to their antioxidant properties. [30–32]. Lately, a number of natural products of traditional medicines and ingredients of healthy foods have been comprehensively explored and subjected to clinical trials to establish as anti-inflammatory agents [33]. Presence of major Phytoconstituents in the methanolic extract of leaves of *P. niruri* makes it a potential candidate for further investigation.

The edema induced by carrageenan was expressed in two phases (first phase and second phase) [34]. In the first phase: a rapid rise in edema was detected instantly after sub-plantar injection of carrageenan. In the second phase (at the end of 2nd hour), a significant increase in edema was detected. The release of prostaglandins is thought to be the main reason for the swelling in second phase [35]. In this study, MEPN inhibited the carrageenan induced edema in a dose-dependent manner and

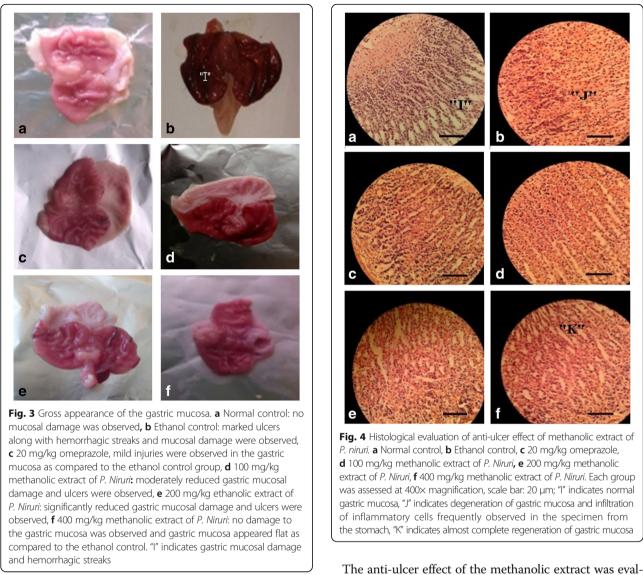

had a potential anti-inflammatory effect in the second phase $(2^{nd}-6^{th} hour)$. In the treatment groups, the development of inflammation in the second phase was less. MEPN might have demonstrated their anti-inflammatory activity by inhibiting the synthesis and release of prostaglandins, proteases, and lysosomal enzymes.

In the present study, the histopathogical examination of the hind paw tissue showed that methanolic extract of *P. niruri* suppressed the massive influx and accumulation of inflammatory cells in the paw tissue after carrageenan induction. The suppressive effects were observed at all doses of the test drugs. However, the present investigation concluded that methanolic extract of *P. niruri* reduced the inflammatory cells infiltration, in a dose-dependent manner and at the higher dose the effect was similar to that of reference drug. The anti-ulcer effect of the methanolic extract was evaluated using ethanol induced gastric ulcer model. Ethanol induced gastric lesions formed due to interference in gastric blood flow which contributes to the development of the hemorrhage and necrotic aspects of tissue injury. Alcohol swiftly penetrates the gastric mucosa superficially causing cell and plasma membrane damage leading to augmented intracellular membrane permeability to sodium and water. The mammoth buildup of calcium describes a chief step in the pathogenesis of gastric mucosal injury. This sequence leads to the demise of cells and erosion of epithelium's surface [36, 37].

The results revealed that the ethanol administration in the control group resulted in immense ulceration in comparison with the normal group. However, treatment with omeprazole at the dose of 20 mg/kg and methanolic extract of *P. niruri* at the doses of 100,200 and 400 mg/kg prior to ethanol administration exhibited significant inhibition. Among the test samples, the best result was

Page 9 of 10

obtained with *P. niruri* at an optimum dose of 400 mg/kg which was potentially effective as compared to the standard drug, omeprazole. Edema, cellular debris and damaged mucosal epithelium were found in ulcerated stomach membranes. Protections against these histopathological changes by MEPN in pre-treated rats were observed, similar to the result of omeprazole.

However, the findings observed in the current studies support and extend previous results that reported the anti-inflammatory and anti-ulcer activities of *Phyllanthus niruri* aerial part and leave extract, respectively. Furthermore, the present studies also revealed a better inhibition of inflammation and gastric ulcer as compare to the previously reported.

Conclusion

In our study the extract exhibited protection against characteristic lesions produced by ethanol administration. This antiulcer effect of methanolic extract of *P. niruri* may be due to both reductions in gastric acid secretion and gastric cytoprotection. Further studies are needed for their exact mechanism of action on gastric acid secretion and gastric cytoprotection. However, the present investigation concluded that the treatment of extracts reduced the ethanol induced ulcer in a dose-dependent manner and at the higher dose (400 mg/kg) the effect was similar to that of reference drug.

In conclusion, MEPN exhibited anti-inflammatory and antiulcerogenic activity. MEPN at the dose of 400 mg/kg showed higher level of cytoprotection. The depletion in inflammation may have occurred due to high flavonoid, triterpenoids, steroids, saponins and tannin content. However, the mechanisms behind these events are still vague. Therefore, further experiments should be undertaken to identify which of the phytoconstituents and mechanisms are involved in the actions illustrated by the results.

Abbreviations

P: Phyllanthus; MEPN: methanolic extract of leaves of *Phyllanthus niruri;* NC: Normal control; CC: Carrageenan control; NSAID: non-steroidal antiinflammatory drugs

Acknowledgements

We are thankful to Department of Pharmacy, Primeasia University, Dhaka-1213, Bangladesh.

Funding

Self-funded by research team.

Availability of data and materials

Data are all contained within the paper.

Authors' contributions

RB, MMB and MSR made substantial contributions to conception design and conduction of research. RM, SA, TB, SUA and MD performed all of the experiments in the laboratory. Data collection, analysis, graphical representation and interpretation were done by RM and MSR. Article was written by RM and RB. Critical revision of the article was done by RHT, AH, and MS. Critical statistical analysis was done by RB. MSR made the necessary corrections in the write up.

Conception, experiment design, overall monitoring and final approval of the article was done by RB. All Authors read and approved the final manuscripts.

Competing interests

All authors declare that they have no conflict of interests.

Consent for publication

Applicable.

Ethics approval and consent to participate

The use of experimental laboratory animals in this study was approved by Biomedical Research Center, University of Dhaka, Bangladesh (DPT/BMRC/ 2015-16/237).

Publisher's Note

Springer Nature remains neutral with regard to jurisdictional claims in published maps and institutional affiliations.

Author details

¹Department of Pharmacy, Primeasia University, Dhaka 1213, Bangladesh. ²Department of Pharmaceutical Technology, Faculty of Pharmacy, University of Dhaka, Dhaka, Bangladesh. ³Department of Biochemistry and Molecular Biology, University of Rajshahi, Rajshahi 6205, Bangladesh. ⁴Department of Pharmaceutical Sciences, North South University, Dhaka 1229, Bangladesh. ⁵Department of Pharmacology, Faculty of Pharmacy, Hamdard University, New Delhi 110062, India.

Received: 15 July 2016 Accepted: 8 May 2017 Published online: 16 May 2017

References

- Fung HB, Kirschenbaum HL. Selective cyclooxygenase-2 inhibitors for the treatment of arthritis. Clin Ther. 1999;7:1131–57.
- Kinoshita M, Noto T, Tamaki H. Effect of a combination of ecabet sodium and cimetidine on experimentally induced gastric lesions and gastric mucosal resistance to ulcerogenic agents in rats. Biol Pharm Bull. 1995;2:223–6.
- Ariyphisi I, Toshiharu A, Sugimura F, Abe M, Matsuo Y, Honda T. Recurrence during maintenance therapy with histamine H2 receptors antagonist in cases of gastric ulcers. Nikon Univ J Med. 1986;28:69–74.
- Campos MM, Mata LV, Callxto JB. Expression of B1 kinin receptors mediating paw edema and formalin-induced nociception. Modulation by glucocorticoids. Can J Physiol Pharmacol. 1995;7:812–9.
- Di Rosa ML, Giroud JP, Willoughby DA. Studies of the mediators of the acute inflammatory response induced in rats in different sites by carrageenan and turpentine. J Pathol. 1971;1:15–29.
- 6. Rates SMK. Plants as source of drugs. Toxicon. 2001;5:603-13.
- Schmeda-Hirschmann G, Yesilada E. Traditional medicine and gastroprotective crude drugs. J Ethnopharmacol. 2005;1:61–6.
- Micali S, Sighinolfi MC, Celia A, De Stefani S, Grande M, Cicero AF, Bianchi G. Can *Phyllanthus niruri* affect the efficacy of extracorporeal shock wave lithotripsy for renal stones? A randomized, prospective, long-term study. J Urol. 2006;3:1020–2.
- Freitas AM, Schor N, Boim MA. The effect of *Phyllanthus niruri* on urinary inhibitors of calcium oxalate crystallization and other factors associated with renal stone formation. BJU Int. 2002;9:829–34.
- 10. Boim MA, Heilberg IP, Schor N. *Phyllanthus niruri* as a promising alternative treatment for nephrolithiasis. Int Braz J Urol. 2010;6:657–64.
- Patel JR, Tripathi P, Sharma V, Chauhan NS, Dixit VK. *Phyllanthus amarus*: ethnomedicinal uses, phytochemistry and pharmacology: a review. J Ethnopharmacol. 2011;2:286–313.
- Porto CRC, Soares LAL, Souza TP, Petrovick PR, Lyra IL, Araújo RF Jr, Aurigena SMZL, Ferreira AA, Guerra GCB. Anti-inflammatory and antinociceptive activities of *Phyllanthus niruri* spray-dried standardized extract. Rev Bras Farmacogn. 2013;1:138–44.
- 13. Santos AR. Analgesic effects of callus culture extracts from selected species of Phyllanthus in mice. J Pharm Pharmacol. 1994;9:755–9.
- Mahmood AA, Khaled AAA, Fouad HA, Yaghma M. Gastroprotective effect of *Phyllanthus niruri* leaf extract against ethanol-induced gastric mucosal injury in rats. Afr J Pharm Pharmacol. 2010;5:226–30.
- Raphael KR, Sabu MC. Antidiabetic activity of *Phyllanthus niruri*. Amala Res Bull. 2000;20:19–25.

- 16. Latha U, Rajesh MG. Hepatoprotective effect of an Ayurvedic medicine. Indian Drugs. 1999;7:470–3.
- Shimizu M. Studies on aldose reductase inhibitors from natural products. II. Active components of a Paraguayan crude drug Para-parai mi, *Phyllanthus niruri*. Chem Pharm Bull. 1989;9:2531–2.
- Thyagarajan SP, Subramanian S. Effect of *Phyllanthus niruri* on chronic carriers of hepatitis B virus. Lancet. 1988;2:764–6.
- Neraliya S, Gaur R. Juvenoid activity in plant extracts against filarial mosquito Culex quinquefasciatus. J Med Aromat Plant Sci. 2004;1:34–8
- 20. Grewal RC. Medicinal Plants. 1st ed. New Delhi: Campus Book International; 1984, p. 298–304.
- Nimmi I, Jahan IA, Hossain MH, Uddin MB, Rana MS, Haq MM. A comparative study on antioxidant properties of two Phyllanthus species growing in Bangladesh, Dhaka University. J Pharm Sci. 2013;11:191–7.
- Formagio AS, Kassuya CA, Neto FF, Volobuff CR, Iriguchi EK, Do C Vieira M, Foglio MA. The flavonoid content and antiproliferative, hypoglycaemic, antiinflammatory and free radical scavenging activities of *Annona dioica* St. Hill. BMC Complement Altern Med. 2013;13:1–8.
- Alsabri SG, Rmeli NB, Zetrini AA, Mohamed SB, Meshri MI, Aburas KM, Bensaber SM, Mrema IA, Mosbah AA, Allahresh KA, Hermann A. Phytochemical, anti-oxidant, anti-microbial, anti-inflammatory and anti-ulcer properties of Helianthemum lippii. J Pharmacogn Phytochem. 2013;2:86–96.
- 24. Kokate CK, Purohit AP, Gokhale SB. "A Textbook of Pharmacognosy". Nirali Prakashan, Pune. 20087. 2005;145–190.
- Winter CA, Risley EA, Nuss GW. Carrageenin-induced edema in hind paw of the rat as an assay for antiinflammatory drugs. Proc Soc Exp Biol Med. 1962;3:544–7.
- 26. Crunkhorn P, Meacock SCR. Mediators of the inflammation induced in the rat paw by carrageenin. Br J Pharmacol. 1971;3:392–402.
- Zhuikova SE, Badmaeva KE, Bakaeva ZV, Samonina GE. Antiulcer effects of the tripeptide PGP and its possible metabolites (PG, GP, glycine, and proline) in different models of ulcer induction in rats. Izv Akad Nauk Ser Biol. 2004;5:485–8.
- Baglikova KE, Trufanova AV, Bakaeva ZV, Samonina GE, Andreeva LA, Klimova PA, Vas'kovsky BV. The influence of hydroxyproline-and prolinecontaining glyproline on ethanol-induced gastric lesions in rats. Mosc Univ Biol Sci Bull. 2009;1:7–11.
- Ganguly AK, Bhatnagar OP. Effect of bilateral adrenalectomy on production of restraint ulcers in the stomach of albino rats. Can J Physiol Pharmacol. 1973;10:748–50.
- Bors W, Michel C. Chemistry of the antioxidant effect of polyphenols. Ann N Y Acad Sci. 2002;1:57–69.
- DeFeudis FV, Papadopoulos V, Drieu K. Ginkgo biloba extracts and cancer: a research area in its infancy. Fundam Clin Pharmacol. 2003;4:405–17.
- Chao JC, Chu CC. Effects of *Ginkgo biloba* extract on cell proliferation and cytotoxicity in human hepatocellular carcinoma cells. World J Gastroenterol. 2004;1:37–41.
- Hong J, Smith TJ, Ho CT, August DA, Yang CS. Effects of purified green and black tea polyphenols on cyclooxygenase-and lipoxygenase-dependent metabolism of arachidonic acid in human colon mucosa and colon tumor tissues. Biochem Pharmacol. 2001;9:1175–83.
- Vinegar R, Schreiber W, Hugo R. Biphasic development of carrageenin edema in rats. J Pharmacol Exp Ther. 1969;1:96–103.
- Matyas KA. Platelet Activating Factor (PAF)-a review of its effects, antagonists and possible future clinical implication, Part I. Drugs. 1991;1:9–29.
- Soll AH. Pathogenesis of peptic ulcer and implications for therapy. N Engl J Med. 1990;13:909–16.
- Surendra S. Evaluation of gastric anti-ulcer activity of fixed oil of tulsi and possible mechanism. Indian J Exp Biol. 1999;3:253–7.

Submit your next manuscript to BioMed Central and we will help you at every step:

- We accept pre-submission inquiries
- Our selector tool helps you to find the most relevant journal
- We provide round the clock customer support
- Convenient online submission
- Thorough peer review
- Inclusion in PubMed and all major indexing services
- Maximum visibility for your research

